



Contents lists available at ScienceDirect

International Journal of Infectious Diseases

journal homepage: www.elsevier.com/locate/ijid



Review

Diabetic foot infections: what have we learned in the last 30 years?



Ilker Uçkay ^{a,b,*}, Javier Aragón-Sánchez ^c, Daniel Lew ^a, Benjamin A. Lipsky ^{a,d}

^a Service of Infectious Diseases, Geneva University Hospitals and Faculty of Medicine, University of Geneva, Geneva, Switzerland

^b Orthopaedic Surgery Service, Geneva University Hospitals and Faculty of Medicine, University of Geneva, 4, rue Gabrielle Perret-Gentil, 1211 Geneva 14, Switzerland

^c Diabetic Foot Unit, Service of Surgery, La Paloma Hospital, Las Palmas de Gran Canaria, Spain

^d Division of Medical Sciences, University of Oxford, Oxford, UK

ARTICLE INFO

Article history:

Received 30 July 2015

Received in revised form 29 September 2015

Accepted 30 September 2015

Corresponding Editor: Eskild Petersen,
Aarhus, Denmark

Keywords:

Diabetic foot infection

Pathogens

Antibiotic

Surgery

Treatment

SUMMARY

Background: Infection is a common epiphomenon of advanced diabetic foot disease and the most common reason for diabetes-related hospitalizations and lower extremity amputations. Major advances have been made in the past three decades in our understanding and management of diabetic foot infections (DFIs). The optimal treatment of DFIs clearly involves multidisciplinary input.

Methods: A comprehensive search of the literature on DFIs from January 1960 through June 2015 was performed, with an emphasis on information published in the past 30 years.

Results: There have been many new insights into the microbiology, diagnosis, and treatment of DFIs, although the implementation of this knowledge in clinical practice has been suboptimal. Today, the use of evidence-based guidelines, multidisciplinary teams, and institution-specific clinical pathways helps guide optimal care of this multifaceted problem. Patients are more often treated in the ambulatory setting, with antibiotic regimens that are more targeted, oral and shorter course, and with more conservative (but earlier) surgical interventions. New diagnostic and therapeutic methods are being developed at an accelerating pace.

Conclusions: The worldwide increase in the incidence of diabetes and longer lifespan of diabetic patients will undoubtedly increase the incidence of DFIs. Clinicians caring for diabetic patients should have an understanding of current methods for preventing, diagnosing, and treating DFIs.

© 2015 The Authors. Published by Elsevier Ltd on behalf of International Society for Infectious Diseases. This is an open access article under the CC BY-NC-ND license (<http://creativecommons.org/licenses/by-nc-nd/4.0/>).

1. Introduction

The incidence of foot infections in persons with diabetes ranges from a lifetime risk of up to 25% in all persons with the diagnosis, to 4% yearly in patients treated in a diabetic foot center.¹ Diabetic foot infections (DFIs) occasionally present as cellulitis or post-traumatic (including postsurgical) infections,² but are most commonly a consequence of ulcerations secondary to progressive peripheral polyneuropathy. This causes a loss of protective sensation, as well as foot deformities, gait disorders, anterior displacement of weight-bearing during walking,³ and reduced mobility. These neurological problems are commonly accompanied by arterial insufficiency and immunological disturbances. Developing a DFI is now the most common diabetes-related reason for hospitalization and lower extremity amputation.⁴ This review aims to review the growth of

knowledge over the past 30 years on the pathogens,^{5,6} radiological diagnosis,⁷ and medical^{8,9,10} and surgical treatments of DFI.¹¹

2. Management of diabetic foot infections: 1985 and 2015

Few of today's clinicians appreciate how limited were the knowledge base and therapeutic arsenal available to manage DFI 30 years ago. Although the problem was common, there were remarkably few scientific papers published on DFIs. The major source of clinical information was textbooks, the most comprehensive of which was *The Diabetic Foot*. The chapter on infection in the first edition, published in 1973, emphasized the importance of vascular insufficiency and gangrene, with little discussion of treatment, and none of the references were specifically on DFI.¹² The third edition (1983) was the first with a DFI reference,¹³ and it was not until the fourth edition (1988) that there was a discussion of wound culture techniques.¹⁴ In the mid 1980s, the general belief was that (1) the major pathophysiological cause of DFIs was limb

* Corresponding author. Tel.: +41 22 372 33 11; fax: +41 22 372 98 02.

E-mail address: ilker.uckay@hcuge.ch (I. Uçkay).

ischemia (especially small vessel disease), leading to gangrene; (2) DFIs were almost always polymicrobial, with obligate anaerobes playing a major role; (3) nearly all patients with a DFI should be hospitalized and treated with broad-spectrum parenteral antibiotic therapy; and (4) severe or apparently non-responsive infections usually required a lower extremity amputation. We now know that virtually all of these concepts were wrong. While the prevalence of diabetic foot disease (especially as a cause of hospitalization) has increased, ulcers and infection, not vascular disease, are now the major underlying cause (Figures 1 and 2).

Progress in the understanding of diabetic foot problems accelerated with the first (of what are now many) diabetic foot meeting, held in Malvern, UK in 1986. In 1987 the American Diabetes Association (ADA) started a Foot Council, which held a symposium at their annual meetings. In 1991 the International Working Group on the Diabetic Foot (IWGDF) held the first of its quadrennial meetings, and the European Association for the Study of Diabetes founded a Diabetic Foot Study Group (with an annual meeting) in 1998.

These scientific organizations and meetings helped trigger a dramatic increase in the number of publications (and citations) on DFIs (Figures 3 and 4). The growth of scientific evidence allowed various organizations to produce guidelines for diabetic foot care, beginning with those of the ADA and IWGDF in the late 1990s. One of the major achievements in the last 30 years was the recognition of the value of a multidisciplinary approach to this complex problem,¹⁵ which led to the opening of specialized diabetic foot centres all over the world. Unfortunately, the implementation and translation of this knowledge into therapeutic success has been more limited. While some centres have improved various parameters of DFI care, many, especially in resource-poor countries, have not. Table 1 summarizes the authors' views on the major changes in our understanding of, and approach to, DFIs since 1985.

3. International recommendations, guidelines, and classifications

There has been a proliferation of guidelines, checklists, and classification schemes regarding DFIs in the last 30 years. The first

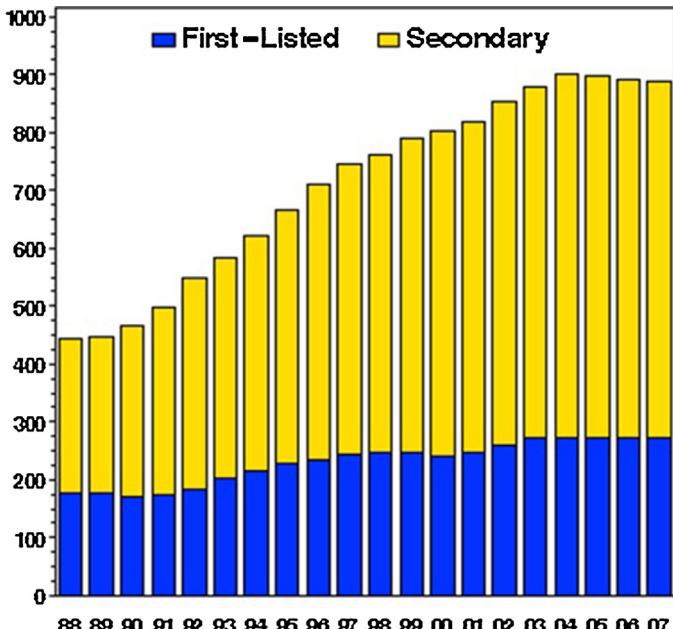

Figure 1. Number of hospital discharges, by year, for diabetes-related lower extremity conditions (in thousands), USA, 1988–2007 (<http://www.cdc.gov/diabetes/statistics>, accessed 30 June 2015).

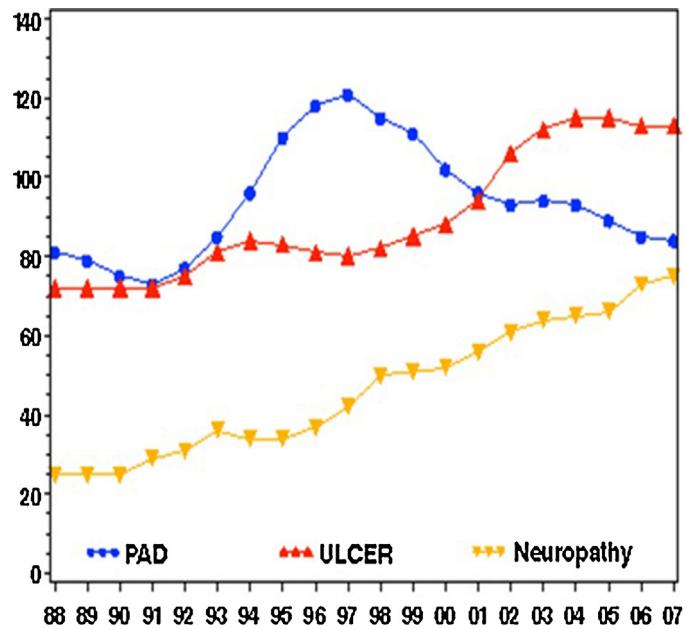

Figure 2. Major causes of hospital discharge, by year, for diabetes-related lower extremity conditions (in thousands), USA, 1988–2007 (<http://www.cdc.gov/diabetes/statistics>, accessed 30 June 2015).

guidelines specifically devoted to DFI, both published in 2004, were those commissioned by the Infectious Diseases Society of America (IDSA) and by the IWGDF. These have been updated,^{16–18} and we refer readers interested in the literature regarding definitions, classifications, differential diagnoses of infection,¹⁹ and guidelines to other literature to our prior publications.^{8,20}

4. Pathogens

Starting in the late 1970s, studies demonstrated that aerobic Gram-positive cocci (especially *Staphylococcus aureus*), often as monomicrobial infections, were the predominant pathogens in DFIs, with aerobic Gram-negative rods found mostly in patients

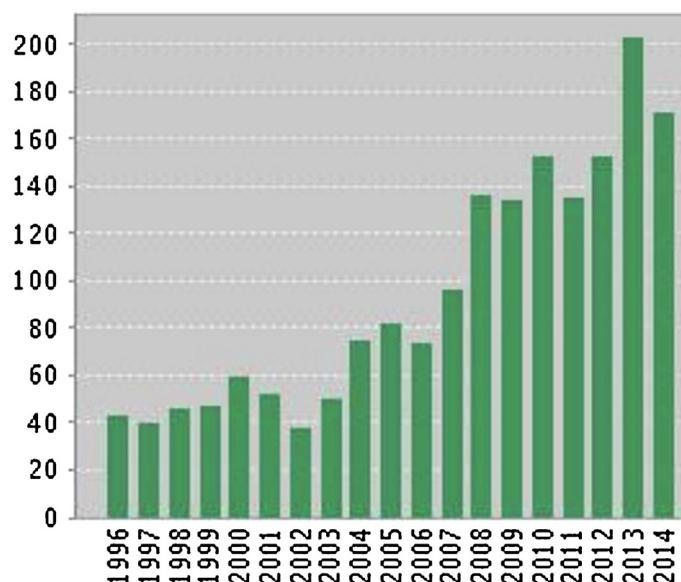

Figure 3. Published items per year located with the search term "diabetic foot infection" in Web of Science.

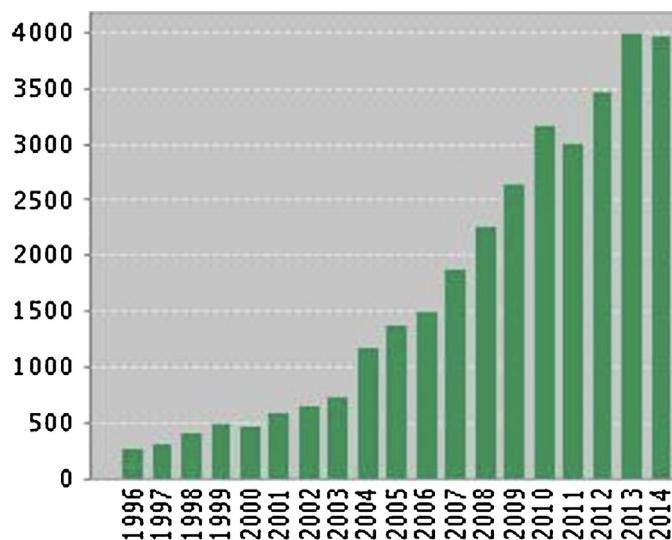

Figure 4. Number of citations per year for published papers located with the search term "diabetic foot infection" in Web of Science.

with chronic, previously treated wounds. In recent years DFIs caused by multidrug-resistant organisms, such as extended-spectrum beta-lactamase-producing Gram-negative rods²¹ or methicillin-resistant *S. aureus* (MRSA), have emerged as a substantial problem. Infection with an antibiotic-resistant organism certainly requires the selection of an agent active against that isolate, but should not otherwise alter therapeutic management.²² Studies of outcomes of DFIs caused by multi-resistant pathogens compared with other organisms have produced conflicting results, with some finding no worse outcomes,^{23,24} while others have.²⁵ In

a previous study, we found that among 48 papers published between 1999 and 2013, only five attempted a comparison of outcomes between DFIs caused by MRSA and those caused by other pathogens.⁵ Overall, there were no clear differences in outcomes, but many trials failed to adjust for case-mix, or to seek a relationship between microbiology and outcomes. Notwithstanding the limitations of the available literature, we do not believe there is a need for any special treatment (other than selecting an active antibiotic agent) for DFIs caused by MRSA.⁵

Until the most recent decade, the majority of studies on the microbiology of DFI were conducted in North America and Europe. In recent years, investigations in warm climates (especially India, but also the Middle East and Africa) have found the most common isolates to be Gram-negative rods, particularly *Pseudomonas aeruginosa*. We can only speculate on the reasons for this disparity, but they may include a hot climate causing foot sweating, the use of poor footwear, a high incidence of patient self-treatment with antimicrobials, frequent foot washing, and suboptimal perineal/hand hygiene.⁸ Thus, clinicians in these regions should consider covering *Enterobacteriaceae* and *Pseudomonas* spp, pending culture and sensitivity results.

When treating DFIs, clinicians have frequently added antibiotic agents that are specifically directed against obligate anaerobic bacteria, especially when the wound is gangrenous or has a fetid odour. However, our recent literature review of DFI studies revealed that anaerobes were infrequent isolates, were not associated with any specific clinical findings, and did not clearly lead to more severe manifestations.⁶ *Bacteroides* and *Peptostreptococcus* have been the two main species reported, but it is uncertain if they are pathogens or colonizers associated with the presence of a greater degree of tissue ischemia or necrosis. Most clinical trials of antimicrobial therapy for DFI have not employed adequate methods to culture anaerobic organisms. One randomized trial

Table 1
Key changes in the knowledge and management of diabetic foot infections in the last 30 years—summary of the authors' views

Research field	1985	2015
Pathogens	Methicillin-susceptible <i>Staphylococcus aureus</i> , streptococci, <i>Enterobacteriaceae</i>	More multidrug-resistant organisms (MRSA, ESBLs) Predominance of Gram-negative pathogens in (sub)tropical climates Aerobic and anaerobic cultures of tissue specimens (soft tissue and bone) Molecular microbiology (e.g., PCR)
Microbiological diagnosis	Standard cultures, usually of swab specimens	Metagenomics MRI; SPECT/CT; PET/CT 4 th /5 th generation cephalosporins; carbapenems; 3 rd /4 th generation fluoroquinolones; linezolid; daptomycin
Imaging	Plain X-rays; scintigraphy (bone, leukocyte scans)	Mostly oral (sometimes after a brief intravenous course), even in the presence of vascular disease or osteomyelitis; some topical; outpatient except for severe infections or complex treatments
Antibiotic agents	Penicillins; 1 st to 3 rd generation cephalosporins; some 2 nd generation fluoroquinolones	Very broad empiric therapy for severe infections; more targeted for mild/moderate infections and for definitive therapy
Route of administration and site of treatment	Initial (sometimes prolonged) intravenous administration, usually in hospital	1–2 weeks for soft tissue infections; 4–6 weeks for osteomyelitis
Spectrum of antibiotic therapy	Relatively broad (directed at Gram-positive and Gram-negative pathogens)	More conservative (tissue sparing) therapeutic (even for osteomyelitis) and preventive surgery; corrective surgery; often in outpatient facilities and specialized diabetic foot centres
Duration of antibiotic therapy	Many weeks for soft tissue infections; ≥6–12 weeks for bone	More percutaneous angioplasty and distal bypasses, including infragenicular
Surgical approach	Aggressive (ablative) therapeutic surgery; inpatient treatment	Clinical guidelines based on systematic reviews; multidisciplinary teams, especially including podiatry; clinical pathways; some behavioural sciences national guidelines; validation of guidelines
Revascularization	Open vascular surgery	Hyperbaric oxygen therapy; granulocyte-stimulating factors; research in stem cell and bacteriophage therapies; microbiome concepts
Management	Mostly individual, empirical approaches	More hydrofibre and silver-containing dressings; studies with topical antibiotics embedded in dressings
guidelines	Individual recommendations and practices on the hospital level	More prospective randomized trials, multicenter studies, and evidence-based (Cochrane) meta-analyses
Adjunctive treatments	Stimulation with growth factors; platelet-rich products; larval biotherapy (maggots)	
Dressing	Simple dressings, with separate use of disinfection agents	
Scientific publications	Mostly case series	

ESBL, extended-spectrum beta-lactamase; MRI, magnetic resonance imaging; MRSA, methicillin-resistant *Staphylococcus aureus*; PET/CT, positron emission tomography/computed tomography; SPECT/CT, single photon emission computed tomography/computed tomography.

optimized for the isolation of anaerobic pathogens reported that among six groups (i.e., Gram-positive anaerobic cocci, *Peptostreptococcus magnus*, *Peptostreptococcus asaccharolyticus*, Gram-positive anaerobic bacilli, Gram-negative anaerobic bacilli, and Gram-negative anaerobic coccobacilli, including here *Bacteroides spp.*), none was associated with worse outcomes.²⁶ Several randomized trials of DFIs, including soft tissue or osteomyelitis cases, have reported similar clinical success rates when comparing regimens with similar anaerobic spectra,^{27,28} and equivalent outcomes with drugs that have broad anaerobic coverage compared to those with a narrower spectrum.^{29–31} Finally, local mycobacterial infections or tetanus are rare causes of DFI.³²

4.1. Microbiome and metagenomics

Standard culture methods, which have changed little in 150 years, are limited by taking several days to complete, being falsely negative in patients receiving antibiotic therapy, and failing to identify many fastidious bacteria. Newer molecular techniques, such as 16S PCR and gene sequencing, typically identify a greater number and variety of bacteria, particularly anaerobes.³³ Metagenomic studies have revealed interplay among bacterial communities in various environments, including wounds, that produce specific clinical 'syndromes'^{33–35} or phenotypic diseases. This recent and rapidly emerging research area may provide more insights into the potential association of the skin (and gastrointestinal) microbiome with DFI.³³

5. Treatment

5.1. Podiatric care

Most patients with a DFI require some form of podiatric care, along with medical, surgical, nursing, and physiotherapeutic interventions.²⁰ The increasing availability of podiatrists in many countries appears to have led to major advances in diabetic foot care, although robust evidence for this is pending.³⁶ Podiatric care is particularly aimed at preventing foot complications and includes debridement of callus³⁷ and necrotic tissue, nail care (especially with onychomycosis), the treatment of blisters, prescribing proper footwear, and fitting orthotic devices. Once complications occur, however, the goal becomes avoiding amputation.

5.2. Systemic antimicrobial therapy

Systemic antibiotic therapy is always necessary for the treatment of clinically infected wounds, but is often insufficient to cure moderate to severe DFIs.¹⁶ This systemic therapy must often be combined with one or more surgical procedures, pressure off-loading, appropriate wound care, and in some cases, arterial revascularization. With a few exceptions,³⁸ almost all of the currently used antimicrobial classes (if not the current generations) were available 30 years ago. What has changed is our awareness of the need to reduce the spectrum and duration of antibiotherapy to try to slow the tide of antibiotic resistance. While initial antibiotic therapy for most patients must be selected empirically, it should largely be based on the assessment of infection severity¹² and knowledge of the local microbial epidemiology. In most regions of the world, the antibiotic regimen should always cover *S. aureus*, but it may be broadened to include Gram-negative isolates in severe infections or if the patient has failed to respond to prior narrower-spectrum therapy. Of note, DFIs can develop rapidly,³⁹ making early follow-up after starting therapy imperative. Necrotizing soft tissue infections of the diabetic foot, including gas gangrene, are uncommon and are

usually caused by mixed aerobic (and sometimes anaerobic) bacteria rather than *Clostridium* species.⁴⁰

Definitive antibiotic therapy should be based on culture and sensitivity results. Even if cultures yield multiple organisms, it may be sufficient to treat only the likeliest pathogens, such as *S. aureus*, streptococci, and *Enterobacteriaceae*. Skin commensals such as coagulase-negative staphylococci, corynebacteria, or *Bacillus spp.*, and low-virulence organisms such as enterococci, can usually be ignored unless cultured from deep, aseptically collected tissue or infections involving osteosynthetic material or hardware. Likewise, the mere presence of skin or mucosal colonization with healthcare-associated MRSA does not oblige the clinician to empirically cover this organism,^{40,41} even in the presence of underlying osteosynthetic material.⁴² Quantitative cultures, which were in vogue in the past, are now rarely done as they are difficult to perform, expensive, and do not add much to deciding which wounds are infected or what organisms to treat.^{35,43,44}

Because most DFIs occur in the setting of peripheral arterial disease, some have raised concerns about how well various antibiotic agents penetrate the infected site, especially bone. This has led many clinicians to prescribe weeks of intravenous antibiotic therapy. The current availability of highly bioavailable oral antibiotics, as well as the acquisition of further evidence of the efficacy of oral antibiotic regimens, has helped change this practice. When prescribed at standard doses, most beta-lactam antibiotics achieve relatively low (albeit therapeutic) tissue levels, as these are time-dependent (not concentration-dependent) drugs. Clindamycin, fluoroquinolones, linezolid, rifampicin, and to some degree, tetracyclines and co-trimoxazole, have good oral bioavailability and penetration in bone, synovia, biofilm, and necrotic tissue.⁸ Few data support the need for parenteral therapy,⁴⁵ and studies are currently underway to compare outcomes of oral versus intravenous therapy for complex musculoskeletal infections, including DFI. Likewise, in a retrospective analysis of more than 2000 episodes of orthopaedic infection, including DFI, we found no evidence of superiority of bactericidal agents over bacteriostatic agents.⁴⁶ Similarly, published randomized controlled DFI trials have failed to show superiority of any particular antibiotic agent or route of administration.⁸ Several systematic reviews of antimicrobial treatments for DFI have concluded that there is insufficient evidence to recommend any particular antimicrobial agent or route of administration.^{47–49}

5.3. Osteomyelitis: diagnosis and therapy

DFIs generally begin when a break in the protective skin barrier allows pathogens to multiply in the soft tissues. Diabetic foot osteomyelitis usually occurs by the contiguous spread of infection from overlying soft tissue. Osteomyelitis is found in up to 15% of patients with a clinically uninfected diabetic foot ulcer; among those with a DFI, however, approximately 20% seen in the outpatient setting and two-thirds who are hospitalized have infected bone at presentation.⁸ Diagnosing osteomyelitis of the diabetic foot can be difficult, especially early in the course. Clinical findings suggesting infection include a deep chronic ulcer over a bony prominence, 'sausage toe' (red, warm, swollen) appearance, and an erythrocyte sedimentation rate >70 mm/h. The only virtually pathognomonic clinical sign is the presence of fragments of bone discharging from a wound. The probe-to-bone test is helpful in diagnosing diabetic foot osteomyelitis if it is correctly performed (with a blunt metal probe) and interpreted (with consideration of the pre-test probability of osteomyelitis). Based on several reports, the sensitivity ranges from about 60% to 87%, specificity from 85% to 91%, and positive predictive value from 87% to 90%, but the negative predictive value is only 56–62%.^{50–52} The criterion standard for diagnosing osteomyelitis remains a culture

of bone and, when possible, histopathological examination.⁵³ Recent prospective trials have shown that culture results of soft tissue or of needle puncture specimens of bone often fail to correlate with transcutaneous or operative bone specimens,⁵⁴ and non-invasive diagnostic approaches for the microbiological assessment of toe osteomyelitis should probably be abandoned.⁵⁵

5.3.1. Radiological assessment of osteomyelitis

As in the past, imaging tests should generally begin with plain X-rays. We now know that inter-observer reproducibility is poor, especially among inexperienced clinicians,⁵⁶ and early osteomyelitis may be missed because it takes several weeks for bone lesions to become radiologically detectable. When plain X-rays are inconclusive, or when more detail of bone or soft tissue abnormalities is required, magnetic resonance imaging (MRI) is superior to the standard radionuclide studies (which have lower specificities). Meta-analyses of the performance of three-phase bone scintigraphy for detecting DFI using only planar imaging, or combined with single photon emission computed tomography (SPECT), report sensitivity of approximately 90%, but specificity of only approximately 50%.⁷ Newer hybrid imaging techniques (SPECT/CT, positron emission tomography (PET)/CT, and PET/MRI) look to be useful, and improved radiopharmaceuticals are on the horizon.⁷

5.3.2. Treatment of osteomyelitis

The past decade has provided much new information on how to treat diabetic foot osteomyelitis. One study of 50 patients with chronic toe osteomyelitis reported that patients who underwent wide surgical resection had a significantly lower relapse rate than those who underwent less aggressive surgery.⁵⁷ Contrary to the teaching of 30 years ago, there are now reports of hundreds of cases of diabetic foot osteomyelitis treated without surgery, with remission rates of 60% to 70%;^{58,59} one recent randomized controlled trial showed similar cure rates for medical and for primarily surgical therapy.⁶⁰ Thus, when the patient or the medical team prefers to avoid surgery, a trial of exclusively antibiotic therapy may be reasonable. Regarding the duration of antibiotic therapy, a systematic review of the treatment of osteomyelitis in patients with and without diabetes found that there was no evidence that antibiotic therapy for more than 4–6 weeks improves outcomes compared with this duration.⁶¹ More recently, a small randomized controlled study found that 6 weeks compared with 12 weeks of antibiotic treatment of diabetic foot osteomyelitis produced similar results.⁶²

5.4. Topical antibiotics, antiseptic disinfectants, and peptides

Superficial, open wounds without extensive cellulitis can potentially be treated with topical antimicrobials.⁹ The few published studies of topical therapy for DFI have employed a variety of antibiotics (e.g., mupirocin, bacitracin, neomycin, chloramphenicol, polymyxin B, and gentamicin), as well as antiseptics.^{9,63} We found no publication reporting on the use of topical fusidic acid for DFI, an agent often misused in other types of superficial skin infection in many parts of the world.⁹ Studies of topical therapy comparing an active agent to a placebo, to another active agent, or as adjuncts to systemic antibiotic therapy, have provided mixed results.⁶⁴ In DFI, topical agents are typically applied in mildly infected (or, inappropriately, in uninfected) wounds, making it difficult to distinguish their clinical benefits from local wound care alone. Just eradicating or reducing microorganisms in the wound is not a sufficient endpoint for efficacy,⁶⁵ any more than their presence is sufficient to define clinical infection. There is no evidence that topical (or systemic) antimicrobial therapy hastens healing of uninfected wounds, or

that it prevents clinically apparent wound infection.^{66,67} A pilot randomized study of treatment in 56 DFI patients found that adding a topical gentamicin-collagen sponge as an adjunct to systemic antibiotic therapy (for up to 28 days), produced a higher infection cure rate compared to systemic antibiotics alone (100% vs. 70%, respectively) at 2 weeks after the end of therapy.⁶³ In another randomized trial, adding a gentamicin-collagen sponge to systemic antibiotic therapy after a minor foot amputation in 50 patients resulted in a significantly shorter (by almost 2 weeks) median stump wound healing time.⁶⁷ The largest study of topical antimicrobial therapy in patients with a DFI (with 835 evaluable patients) found that treatment with an investigational antimicrobial peptide cream (pexiganan) produced rates of clinical cure, pathogen eradication, and wound healing similar to those in patients treated with an oral fluoroquinolone antibiotic (ofloxacin).⁶⁸ Further studies of this agent in treating mild DFI are currently underway.

Many studies have assessed topical disinfectants or antiseptics for the treatment of DFI, including compounds with silver,⁶⁹ povidone or cadexomer iodine, or hypochlorite. The majority of these studies used ulcer healing, rather than resolution or prevention of infection, as the primary outcome. None of these agents has demonstrated superior outcomes compared to non-antiseptic dressings.⁸ Likewise, recent systematic reviews have found that various other dressings, such as foam,^{70,71} hydrocolloid,⁷² or alginate,⁷³ offer no advantage over other dressings for ulcer healing or resolution of infection.⁸ Thus, as was true three decades ago, dressing changes with simple gauze and saline solution alone appears to be sufficient for most patients.

5.5. Antibiotic misuse

Excessive and inappropriate uses of antibiotics have profound negative effects, firstly for the patient, but also for the health care system and society as a whole.⁹ Diabetic foot experts,^{74,75} including the authors of the most recent IDSA¹⁶ and IWGDF¹⁸ guidelines on DFI, the European Wound Management Association policy document,⁶⁵ and the Scottish consensus statement,⁷⁶ recommend not treating clinically uninfected ulcers with antibiotic therapy. One double-blind, placebo-controlled trial in which 39 patients with an 'uncomplicated' neuropathic diabetic foot ulcer were treated with either antibiotic therapy (oral amoxicillin-clavulanate) or placebo found no difference in the wound healing rates.⁷⁷ Similarly, a study of patients with neuropathic (presumably uninfected) foot ulcers found no significant difference in ulcer healing for 25 patients treated with parenteral antibiotic therapy (ceftriaxone) compared to 25 controls not treated with antibiotics.⁷⁸ A large registry study in Sweden showed that providing web-based information on appropriate ulcer care was associated with a highly significant reduction in antibiotic prescribing for these wounds, from 71% to 29%.⁷⁹ This finding not only supports the premise that antibiotics are not necessary in the majority of ulcers (presumably those that are uninfected) treated with appropriate wound care, but also that it is possible to improve antibiotic prescribing by clinicians.

5.6. Surgery

Surgery undoubtedly plays an important role in the treatment of many types of DFI (see Figures 5–7),^{80–82} but until recently there has been limited evidence regarding what constitutes optimal surgical treatment.⁸³ The major aims of surgery in DFIs are to evacuate pus, remove necrotic tissue, and minimize the risk of further spread.^{80,84} Bad outcomes are often related to a delayed diagnosis, leading to extensive destruction of the soft tissue.⁸⁵ Despite a strong emphasis in recent guidelines and consensus



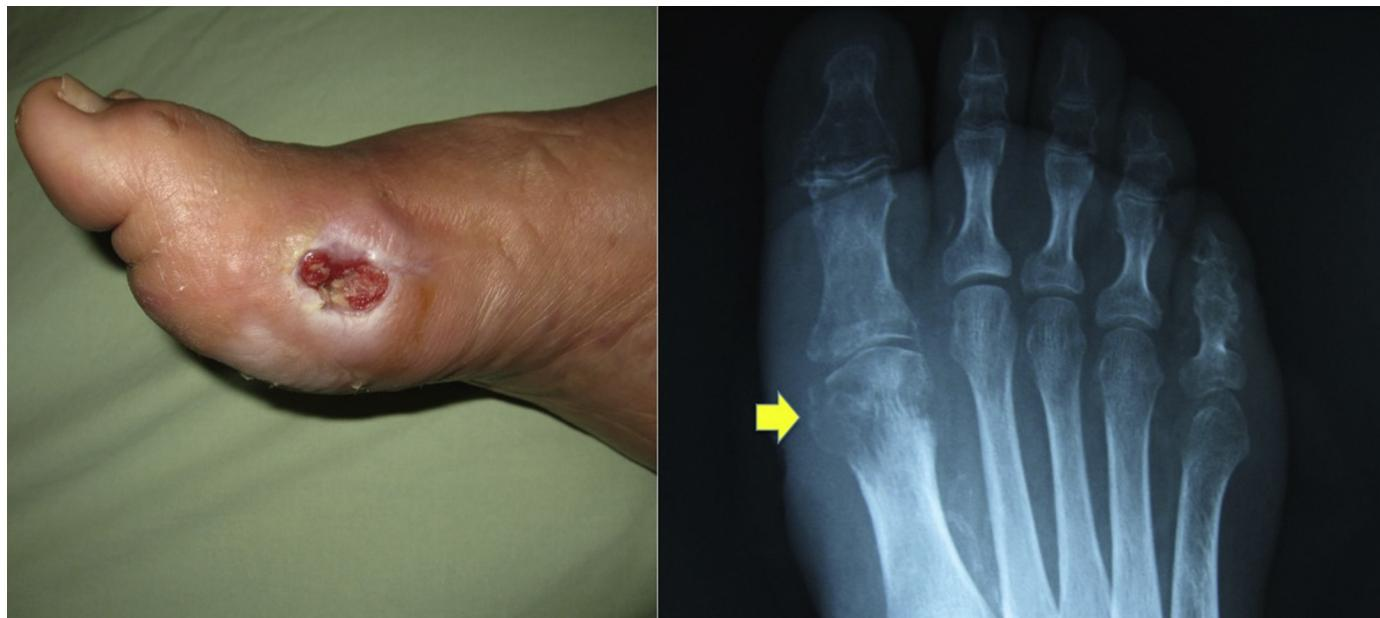

Figure 5. Ulcer over the first metatarsal head: X-ray showing cortical destruction of the first metatarsal head.

documents on the importance of prompt surgical intervention in many DFIs, it is frequently delayed, sometimes leading to amputation.^{86,87} More conservative surgery for the treatment of DFIs is now possible because we better understand the compartmental anatomy of the foot and the ways in which infection spreads.^{88,89} Furthermore, it is clear that there are more types of foot infection than just 'abscesses' and 'diabetic gangrene'.⁹⁰ We now also appreciate that combining needed ablative foot surgery with prompt revascularization can improve the rate of limb salvage.⁹¹ And, finally, new wound therapies have improved the postoperative care for these patients.⁹²

Any foot compartment affected by infection should be opened quickly to reduce the compartmental pressure.⁹³ Contrary to previously held beliefs, fascial planes do not constrain the spread of

infection.⁹⁴ Although unproven, MRI may play a role in planning the surgical approach.^{85,95} Unfortunately, there is no classification that defines either the point at which surgery is absolutely necessary, or when it is likely to produce a better outcome than further medical therapy.^{96–98} It is now clear, however, that in most cases 'conservative' surgery (i.e., resection of just the affected bone, without amputation)^{96,99–101} or antibiotic therapy alone can treat osteomyelitis successfully.

The optimal timing of surgery for DFI is not well defined, but prompt surgery, including revascularization when necessary, may reduce the need for above-ankle amputations.^{102–104} The rate of success, including avoiding lower extremity amputation, in DFIs, depends on the approach taken by the treating surgeon,¹⁰⁵ which often reflects his or her experience and skills. When amputation is



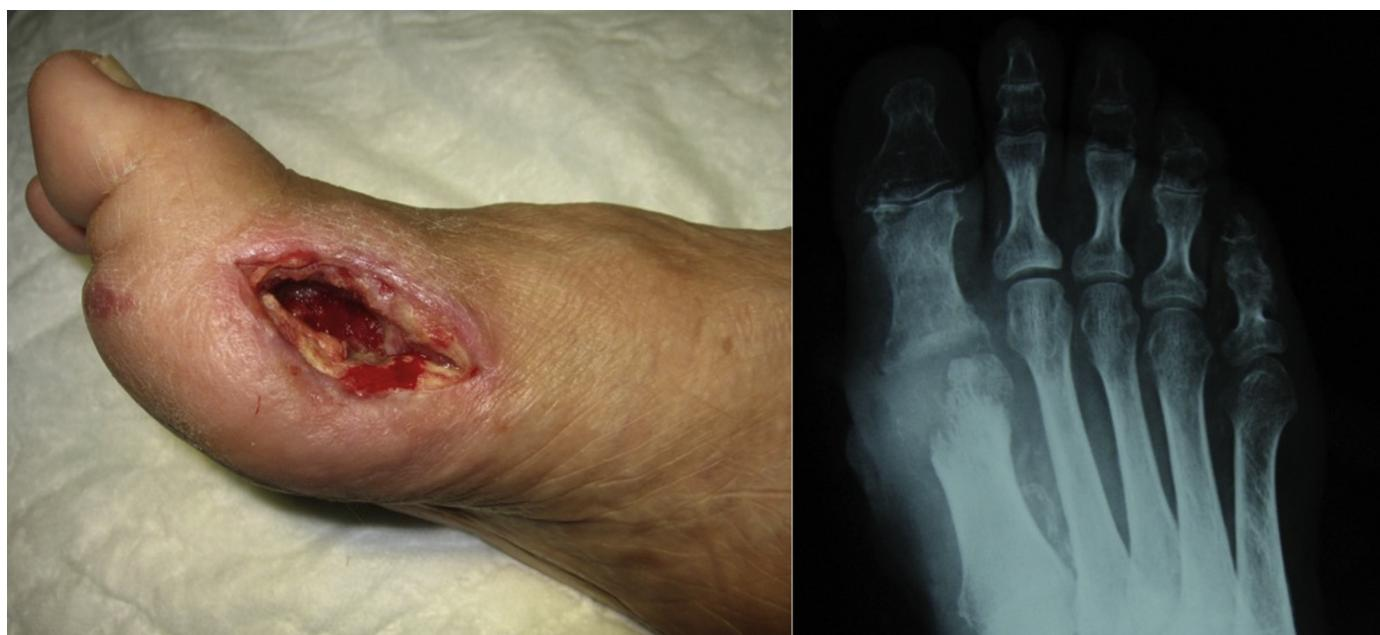

Figure 6. Postoperative view: X-ray showing the bone that was removed.



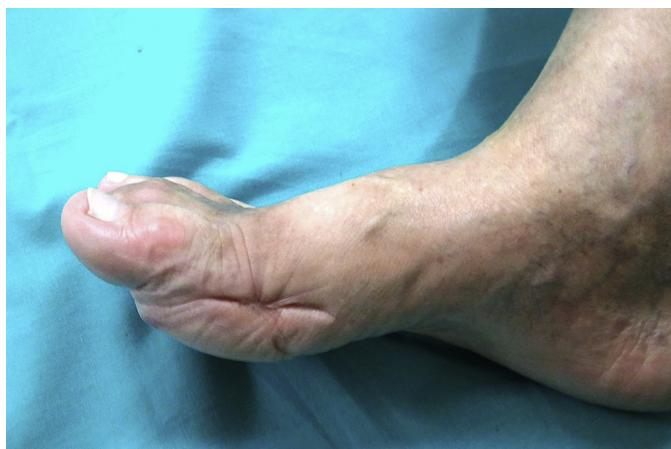

Figure 7. Total healing of the wound.

performed, both the vertical level of the limb/foot and the horizontal anatomical involvement help determine wound healing. In a recent study of diabetic foot osteomyelitis cases that were treated surgically, those involving the first metatarsal joint were less likely to heal than those in other locations, such as the lesser toes.¹⁰⁶ For patients with wet gangrene or sepsis, a two-stage amputation (initial guillotine with later revision) may lead to better primary stump healing than a one-stage procedure.¹⁰⁷ Contrary to previous beliefs, soft tissue coverage by skin grafting or flaps is possible if needed, even in ischemic areas.¹⁰⁸

6. Negative-pressure wound therapy

We now have wound healing devices that were not even dreamed of 30 years ago. Negative-pressure wound therapy (NPWT), introduced about 20 years ago, is now widely used for accelerating wound healing. There are, however, few published data on the usefulness of this method for treating infected soft tissue or bone.¹⁰⁹ A systematic review identified four randomized trials of NPWT for diabetic foot wounds.¹¹⁰ While all, including a multicenter study that enrolled 342 patients,¹¹¹ found that wounds treated with NPWT healed more rapidly than those receiving conventional dressings, the quality of each of the studies was weak and there was heterogeneity in the outcomes studied and patients selected.^{112,113} A more recent meta-analysis of four randomized trials in diabetic foot ulcers concluded that NPWT results in more effective and faster wound healing and may reduce potential infective complications.¹¹³ A Cochrane review identified two large trials that reported superior ulcer healing results with NPWT compared to moist dressing alone, but three other smaller trials did not confirm this finding. None of these trials dealt with infection.¹¹⁴ NPWT can be combined with simultaneous wound irrigation or the instillation of antiseptics or antibiotics to reduce the 'wound bed bioburden,' but the effectiveness of these methods for curing or preventing infection is as yet unclear.¹¹⁵ One case-control study including 82 diabetic patients demonstrated a significantly shorter length of hospital stay and a reduced number of surgical visits in patients treated with negative pressure therapy with antimicrobial installation compared to negative pressure therapy without installation.¹¹⁶ More trials are needed to better understand what role this instillation technique may have in treating DFI.

7. Off-loading

Off-loading pressure from an ulcer is critical to getting it to heal, including those that are infected.¹¹⁷ This was, is, and will be the

cornerstone of both treatment and secondary prevention. The criterion standard method for off-loading – the total contact cast – leads to ulcer healing in over 90% of cases and has been available for decades.¹¹⁷ What is new is recognizing that the key to its success is that it is non-removable, ensuring patient adherence.¹¹⁸ For patients with little or no foot deformity, prefabricated extra depth footwear with a stiff rocker bottom walking sole is usually sufficient. Cases with a moderate deformity may require custom-made shoes with custom-moulded, full-contact insoles. Off-loading can be partial and surgical, e.g., performing a flexor tenotomy in a patient with claw toes. An elective surgical approach may be right when conservative therapy has failed to prevent severe deformity or joint instability, or in the presence of ulcerating hammer and claw toes.¹¹⁹

Clinicians should generally explain to the patient the benefit of off-loading, but a recent Cochrane analysis of patient education for preventing diabetic foot ulcers found that it may positively influence short-term results, but overall there is still insufficiently robust evidence that limited education alone is effective in achieving a significant reduction in the incidence of foot ulceration and amputation.^{120,121}

8. Adjunctive treatments

8.1. Hyperbaric oxygen therapy

The value of hyperbaric oxygen therapy (HBOT) for DFI continues to be hotly debated.⁸ A 2012 Cochrane systematic review concluded that HBOT significantly increased ulcer healing in the short term, but not the long term; because of the flawed trials, however, they were not confident in the results.¹²² Some studies suggest that HBOT facilitates wound healing and decreases rates of lower extremity amputation in diabetic patients with a foot ulcer or postsurgical amputation wound,^{123,124} but most experience is retrospective and non-comparative.¹²⁵ There are, however, no published data directly related to the effect of HBOT on infectious aspects (either soft tissue or bone) of the diabetic foot.¹²⁶

8.2. Wound stimulating factors

Several studies have examined the value of granulocyte-colony stimulating factors for treating DFI or ulcers. A Cochrane review based on five randomized trials concluded that these treatments did not increase infection remission, but may reduce the need for surgical interventions, especially amputations, and the duration of hospitalization.¹²⁷ Well-designed studies of platelet-derived growth factors^{128,129} and skin substitutes have not shown any specific benefit regarding resolution or prevention of infection.¹³⁰ Likewise, a Cochrane review found no evidence of benefit for autologous platelet-rich plasma in the treatment of chronic wounds.¹³¹

8.3. Stem cell therapy

In recent years there has been less research using growth factors on diabetic foot wounds and more employing stem cells.¹³² Most of the initial studies used angiogenic growth factors alone, but the limited efficacy prompted studies investigating the potential benefits of cell-based therapy.^{133,134} Studies on the local injection of unselected bone marrow-derived (or peripheral blood-derived) mononuclear cells in patients with severe peripheral arterial disease provided encouraging results, but the treatment did not provide complete revascularization, probably due to the limited delivery of specific angiogenic cells in the mixed cell population.¹³⁵ Later studies found that autologous bone marrow cell transplantation in ischemic diabetic foot ulcers increased leg perfusion and reduced

the risk of amputations.¹³⁶ Studies using umbilical cord stem cells have also reported encouraging results.¹³⁶ One investigation of adipose tissue-derived stem cell implantation in patients with critical limb ischemia, some of whom were diabetic, demonstrated considerable angiogenesis.¹³⁷ Other investigators have also successfully harvested adipose tissue stem cells from the abdominal subcutaneous fat.¹³⁸ While stem cell therapy shows encouraging results regarding angiogenesis, it currently has no proven direct effect on infection.

9. Limb revascularization

Peripheral arterial disease is present in about 50% of patients with a DFI, and it appears to be an independent risk factor for limb loss.¹³⁹ Revascularization of the foot in diabetic patients can now be accomplished by either arterial bypass surgery or endovascular interventions, with limited evidence to support selecting one technique over the other. Available data suggest that patients with a life-expectancy of more than 2 years and extensive stenoses have superior outcomes with open surgery.¹⁴⁰ However, using endovascular angioplasty can reach the infragenicular region, which was not possible until the most recent decade.¹⁴¹ While revascularization may be crucial for a critically ischemic limb, it probably has no directly beneficial effect on infection, other than to provide adequate perfusion to ensure the delivery of systemically administered antibiotics.

10. Clinical pathways, guidelines, and bundle interventions

As noted above, there are now several evidence-based DFI guidelines that have been shown to provide validated approaches to optimize outcomes.²⁰ All address the critical importance of multidisciplinary teams,¹⁶ which have repeatedly been shown to help avoid adverse outcomes in both inpatients and outpatients with DFIs.¹⁴² The deployment of teams is, however, hampered by several logistical problems: (1) it is often difficult to bring team members together outside of a fixed meeting time; (2) the number of patients requiring evaluation often requires more time than is available for fixed team meetings; (3) members of the team often turnover; and (4) funding for team members' time or for administrative support is often lacking. A new concept to provide the advantages of a multidisciplinary team while overcoming some of the logistical problems is the use of a clinical pathway (preferably accompanied by electronic order-sets).¹⁴³ Clinical pathways may uncover improper diagnostic or therapeutic approaches, or bottlenecks in providing optimal care. Order-sets provide a powerful tool to implement 'bundles' (multiple simultaneous interventions) and to encourage and facilitate optimal and evidence-based care.¹⁴⁴ Although studies to date have been limited to before-and-after designs, teams and order-sets may help to optimize (and minimize) the use of antibiotic agents, reduce costs, and prevent unnecessary amputations.¹⁴²

11. Future research

Increasing antibiotic resistance has stimulated research addressing various types of non-antibiotic treatment for DFIs. Among these, photodynamic inactivation,¹⁴⁵ bactericidal laser therapy,¹⁴⁶ and bacteriophages¹⁴⁷ appear to show promise. Using telemedicine diagnostic support in the home environment may also allow needed foot assessment as well as expert consultative advice. Recently, investigators have developed a photographic foot imaging device for use in home monitoring for the early diagnosis of foot ulcers and pre-ulcerative lesions in diabetic patients.¹⁴⁸ Home monitoring of foot temperatures by infrared thermometry, with modification of activity when the temperature is elevated, has been shown to be

reduce foot ulceration in patients with diabetes.¹⁴⁹ Infrared thermal cameras may be useful to detect infections or to predict which patients are at risk of future foot complications,¹⁵⁰ including infections.¹⁵¹ A study of 38 patients with a diabetic foot complication found that diagnosis based on the combination of photographic and temperature sensing devices was both sensitive and specific, with good intra-observer agreement.¹⁵² Likewise, a quantum dot-based foot mapping system (utilizing a red dot to show the presence of bacteria and a green one to show areas of accumulating inflammation) may help to visualize infection and differentiate it from sterile inflammation.¹⁵³ Finally, given the high recurrence rates of neuropathic foot ulcers, helping patients to modify their walking pattern, perhaps with feedback-based approaches, may prove useful.¹⁵⁴ Employing other forms of physical therapy and rehabilitation may also help improve the outcomes of DFI.¹⁵⁵

12. Conclusions

DFIs are a common, complex, and costly problem that will almost certainly increase in prevalence in the near future. Clinical research over the past three decades has markedly increased our understanding of the pathophysiology, diagnosis, and treatment of both soft tissue and bone infections. The task now is to implement available validated guidelines, to audit processes and outcomes, to educate providers and patients, and to further advance research.

Acknowledgements

We are indebted to our colleagues in the services of Orthopaedic Surgery, Diabetology, and Microbiology of Geneva University Hospitals, Switzerland, University of Oxford, UK, and La Paloma Hospital in Las Palmas, Spain.

Ethics statement: Not required for this review.

Conflict of interest: There was no funding for the preparation of this manuscript. BAL has served as a consultant to KCI/Acelity, Innocoll, and Dipexium. DL has served as a consultant to Basilea. IU has received research funding from Innocoll. JAS has no conflicts of interest. However, the content of this paper has no relation with the consultancy of any of the authors.

Author contributions: All authors contributed to the writing and reviewing of the manuscript.

Bullet points:

- Our understanding of the pathophysiology, diagnosis, and treatment of diabetic foot infections has improved dramatically in the past 30 years.
- The development and validation of guidelines on diabetic foot infections have provided an evidence-based approach to their management.
- We now better know factors that affect the causative pathogens in diabetic foot infections, allowing improved empiric antibiotic therapy.
- Technology has improved our ability to diagnose osteomyelitis of the diabetic foot, and studies have clarified the roles of antibiotic and surgical treatment of this infection.
- Many new technologies are now under evaluation, but the basic principles of properly diagnosing infection, obtaining a specimen for culture, selecting and refining antibiotic therapy, rapidly undertaking the surgical interventions required, ensuring adequate arterial perfusion, and off-loading pressure remain the keys to good outcomes.

References

1. Singh N, Armstrong DG, Lipsky BA. Preventing foot ulcers in patients with diabetes. *JAMA* 2005;293:217–28.

2. Uçkay I, Hoffmeyer P, Lew D, Pittet D. Prevention of surgical site infections in orthopedic surgery and bone trauma: state-of-the-art update. *J Hosp Infect* 2012;**84**:5–12.
3. Pataky Z, Assal JP, Conne P, Vuagnat H, Golay A. Plantar pressure distribution in type 2 diabetic patients without peripheral neuropathy and peripheral vascular disease. *Diabet Med* 2005;**22**:762–7.
4. Zingg M, Nicodème JD, Uçkay I, Ray A, Suvà D. Lower limb amputation: indication, preoperative workup and complications. *Rev Med Suisse* 2014;**17**:2409–13.
5. Zenelaj B, Bouvet C, Lipsky BA, Uçkay I. Do diabetic foot infections with methicillin-resistant *Staphylococcus aureus* differ from those with other pathogens? *Int J Low Extrem Wounds* 2014;**13**:263–72.
6. Charles PG, Uçkay I, Kressmann B, Emonet S, Lipsky BA. The role of anaerobes in diabetic foot infections. *Anaerobe* 2015;**34**:8–13.
7. Glaudemans AW, Uçkay I, Lipsky BA. Challenges in diagnosing infection in the diabetic foot. *Diabet Med* 2015;**32**:748–59.
8. Uçkay I, Gariani K, Pataky Z, Lipsky BA. Diabetic foot infections: state-of-the-art. *Diabetes Obes Metab* 2014;**16**:305–16.
9. Abbas M, Uckay I, Lipsky BA. In diabetic foot infections antibiotics are to treat infection, not to heal wounds. *Expert Opin Pharmacother* 2015;**16**:821–32.
10. Lázaro-Martínez JL, Aragón-Sánchez J, García-Morales E. Antibiotics versus conservative surgery for treating diabetic foot osteomyelitis: a randomized comparative trial. *Diabetes Care* 2014;**37**:789–95.
11. Boulton AJ. The diabetic foot: from art to science. The 18th Camillo Golgi Lecture. *Diabetologia* 2004;**47**:1343–53.
12. Little JR, Levin ME, O'Neal LW, Mosby CO. Bacteriology and the diabetic foot. In: Levin ME, O'Neal LW, editors. *The diabetic foot*. St Louis: Mosby; 1973. p. 86–96.
13. Little JR, Kobayashi GS, Sonnenwirth AC. Infection of the diabetic foot. In: Levin ME, O'Neal LW, editors. *The diabetic foot*. 3rd ed., St Louis: Mosby; 1983. p. 133–47.
14. Little JR, Kobayashi GS. Infection of the diabetic foot. In: Levin ME, O'Neal LW, editors. *The diabetic foot*. 4th ed., St Louis: Mosby; 1988. p. 104–18.
15. Edmonds MD, Blundell MP, Morris ME, Thomas EM, Cotton LT, Watkins PJ. Improved survival of the diabetic foot: the role of a specialized foot clinic. *Q J Med* 1986;**60**:763–71.
16. Lipsky BA, Berendt AR, Cornia PB, Pile JC, Peters EJ, Armstrong DG, et al. 2012 Infectious Diseases Society of America clinical practice guideline for the diagnosis and treatment of diabetic foot infections. *Clin Infect Dis* 2012;**54**:132–73.
17. Gariani K, Uçkay I, Lipsky BA. Managing diabetic foot infections: a review of the new guidelines. *Acta Chir Belg* 2014;**114**:7–16.
18. Lipsky BA, Aragón-Sánchez J, Diggle M, Embil J, Kono S, Lavery LA, et al. International working group on the diabetic foot guidance on the diagnosis and management of foot infections in persons with diabetes. *Diabetes Metab Res Rev* 2015. <http://dx.doi.org/10.1002/dmrr.2694> [Epub ahead of print].
19. Ertugrul BM, Lipsky BA, Savk O. Osteomyelitis or Charcot neuro-osteoarthropathy? Differentiating these disorders in diabetic patients with a foot problem. *Diabet Foot Ankle* 2013;**5**:4–12.
20. Darbellay P, Uçkay I, Dominguez D, Mugnai D, Filtri L, Lew D, et al. Diabetic foot infection: a multidisciplinary approach. *Rev Med Suisse* 2011;**7**:894–7.
21. Varaiya AY, Dogra JD, Kulkarni MH, Bhalekar PN. Extended-spectrum beta-lactamase-producing *Escherichia coli* and *Klebsiella pneumoniae* in diabetic foot infections. *Indian J Pathol Microbiol* 2008;**51**:370–2.
22. Uçkay I, Lübbeke A, Harbarth S, Emonet S, Tovmirzaeva L, Agostinho A, et al. Low risk despite high endemicity of methicillin-resistant *Staphylococcus aureus* infections following elective total joint arthroplasty: a 12-year experience. *Ann Med* 2012;**44**:360–8.
23. Byren I, Peters EJ, Hoey C, Berendt A, Lipsky BA. Pharmacotherapy of diabetic foot osteomyelitis. *Expert Opin Pharmacother* 2009;**10**:3033–47.
24. Dang CN, Prasad YD, Boulton AJ, Jude EB. Methicillin-resistant *Staphylococcus aureus* in the diabetic foot clinic: a worsening problem. *Diabet Med* 2003;**20**:159–61.
25. Gadepalli R, Dhawan B, Sreenivas V, Kapil A, Ammini AC, Chaudhry R. A clinicomicrobiological study of diabetic foot ulcers in an Indian tertiary care hospital. *Diabetes Care* 2006;**29**:1727–32.
26. Lipsky BA, Armstrong DG, Citron DM, Tice AD, Morgenstern DE, Abramson MA. Ertapenem versus piperacillin/tazobactam for diabetic foot infections: prospective, randomised, controlled, double-blinded, multicentre trial. *Lancet* 2005;**366**:1695–703.
27. Lauf L, Ozsvár Z, Mitha I, Regöly-Mérei J, Embil JM, Cooper A, et al. Phase 3 study comparing tigecycline and ertapenem in patients with diabetic foot infections with and without osteomyelitis. *Diagn Microbiol Infect Dis* 2014;**78**:469–80.
28. Vardakas KZ, Horianopoulou M, Falagas ME. Factors associated with treatment failure in patients with diabetic foot infections: an analysis of data from randomized controlled trials. *Diabetes Res Clin Pract* 2008;**80**:344–51.
29. Schaper NC, Dryden M, Kujath P, Nathwani D, Arvis P, Reimnitz P, et al. Efficacy and safety of IV/PO moxifloxacin and IV piperacillin/tazobactam followed by PO amoxicillin/clavulanic acid in the treatment of diabetic foot infections: results of the RELIEF study. *Infection* 2013;**41**:175–86.
30. Clay PG, Graham MR, Lindsey CC, Lamp KC, Freeman C, Glaros A. Clinical efficacy, tolerability, and cost savings associated with the use of open-label metronidazole plus ceftriaxone once daily compared with ticarcillin/clavulanate every 6 hours as empiric treatment for diabetic lower-extremity infections in older males. *Am J Geriatr Pharmacother* 2004;**2**:181–9.
31. Lipsky BA, Giordano P, Choudhri S, Song J. Treating diabetic foot infections with sequential intravenous to oral moxifloxacin compared with piperacillin-tazobactam/amoxicillin-clavulanate. *J Antimicrob Chemother* 2007;**60**:370–6.
32. Farnworth E, Roberts A, Rangaraj A, Minhas U, Holloway S, et al. Tetanus in patients with chronic wounds—are we aware? *Int Wound J* 2012;**9**:93–9.
33. Lavigne JP, Sotto A, Dunyach-Remy C, Lipsky BA. New molecular techniques to study the skin microbiota of diabetic foot ulcers. *Adv Wound Care* 2015;**4**:38–49.
34. Dowd SE, Sun Y, Secor PR, Rhoads DD, Wolcott BM, James GA, et al. Survey of bacterial diversity in chronic wounds using pyrosequencing, DGGE, and full ribosome shotgun sequencing. *BMC Microbiol* 2008;**8**:43.
35. Spichler A, Hurwitz BL, Armstrong DG, Lipsky BA. Microbiology of diabetic foot infections: from Louis Pasteur to 'crime scene investigation'. *BMC Med* 2015;**13**:2.
36. Buckley CM, Perry IJ, Bradley CP, Kearney PM. Does contact with a podiatrist prevent the occurrence of a lower extremity amputation in people with diabetes? A systematic review and meta-analysis. *BMJ Open* 2013;**3**.
37. Pataky Z, Golay A, Faravel L, Da Silva J, Makoundou V, Peter-Riesch B, et al. The impact of callous on the magnitude and duration of plantar pressure in patients with diabetes mellitus. A callus may cause 18,600 kilograms of excess plantar pressure per day. *Diabetes Metab* 2002;**28**:356–61.
38. Jugun K, Vaudaux P, Garbino J, Paganini L, Hoffmeyer P, Lew D, et al. The safety and efficacy of high-dose daptomycin combined with rifampicin for the treatment of Gram-positive osteoarticular infections. *Int Orthop* 2013;**37**:1375–80.
39. Tobalem M, Uçkay I. Images in clinical medicine. Evolution of a diabetic foot infection. *N Engl J Med* 2013;**369**:2252.
40. Kono S, Nakagawachi R, Arata J, Lipsky BA. Massive gas-forming gangrene in a diabetic foot infection. *Clin Res Foot Ankle* 2014;**3**. <http://dx.doi.org/10.4172/2329-910X.1000101>.
41. Reber A, Moldovan A, Dunkel N, Emonet S, Rohner P, Tahintzi P, et al. Should the methicillin-resistant *Staphylococcus aureus* carriage status be used as a guide to treatment for skin and soft tissue infections? *J Infect* 2012;**64**:513–9.
42. Uçkay I, Teterycz D, Ferry T, Harbarth S, Lübbeke A, Emonet S, et al. Poor utility of MRSA screening to predict staphylococcal species in orthopedic implant infections. *J Hosp Infect* 2009;**73**:89–91.
43. Uçkay I, Jugun K, Gamulin A, Wagener J, Hoffmeyer P, Lew D. Chronic osteomyelitis. *Curr Infect Dis Rep* 2012;**14**:566–75.
44. Kallstrom G. Are quantitative bacterial wound cultures useful? *Clin Microbiol Rev* 2014;**52**:2753–6.
45. Li HK, Agwuewu A, English M, Bejon P. An unsupported preference for intravenous antibiotics. *PLoS Med* 2015;**12**:1001825.
46. Betz M, Landelle C, Lipsky BA, Uçkay I. Letter to the Editor concerning the review of Prof. Sheldon L. Kaplan "Recent lessons for the management of bone and joint infections"—bacteriostatic or bactericidal agents in osteoarticular infections? *J Infect* 2015;**71**:144–6.
47. Nelson EA, O'Meara S, Golder S, Dalton J, Craig D, Iglesias C. Systematic review of antimicrobial treatments for diabetic foot ulcers. *Diabet Med* 2006;**23**:348–59.
48. Peters EJB, Aragón-Sánchez J, Bakker K, Boyko EJ, Diggle M, Embil JM, et al. A systematic review of interventions in the management of infection in the diabetic foot. *Diabetes Metab Res Rev* 2015. <http://dx.doi.org/10.1002/dmrr.2706> [Epub ahead of print].
49. Selva Olid A, Barajas-Nava LA, Gianneo OD, Solà I, Bonfill Cosp X, Lipsky BA. Systemic antibiotics for treating diabetic foot infections. *Cochrane Database Syst Rev* 2015;**9**:CD009061. <http://dx.doi.org/10.1002/14651858.CD009061.pub2>.
50. Grayson ML, Gibbons GW, Balogh K, Levin E, Karchmer AW. Probing to bone in infected pedal ulcers. A clinical sign of underlying osteomyelitis in diabetic patients. *JAMA* 1995;**273**:721–3.
51. Lavery LA, Armstrong DG, Peters EJ, Lipsky BA. Probe-to-bone test for diagnosing diabetic foot osteomyelitis: reliable or relic? *Diabetes Care* 2007;**30**:270–4.
52. Mutluoglu M, Uzun G, Sildiroglu O, Turhan V, Mutlu H, Yıldız S. Performance of the probe-to-bone test in a population suspected of having osteomyelitis of the foot in diabetics. *J Am Podiatr Med Assoc* 2012;**102**:369–73.
53. Lipsky BA, Peters EJ, Senneville E, Berendt AR, Embil JM, Lavery LA, et al. Expert opinion on the management of infections in the diabetic foot. *Diabetes Metab Res Rev* 2012;**28**:163–78.
54. Senneville E, Morant H, Descamps D, Dekeyser S, Beltrand E, Singer B, et al. Needle puncture and transcutaneous bone biopsy cultures are inconsistent in patients with diabetes and suspected osteomyelitis of the foot. *Clin Infect Dis* 2009;**48**:888–93.
55. Bernard L, Assal M, Garzoni C, Uçkay I. Predicting the pathogen of diabetic toe osteomyelitis by two consecutive ulcer cultures with bone contact. *Eur J Clin Microbiol Infect Dis* 2011;**30**:279–81.
56. Alvaro-Afonso FJ, Lazar-Martinez JL, Aragón-Sánchez J, Garcia-Morales E, Cecilia-Matilla A, Beneit-Montesinos JV. Interobserver and intraobserver reproducibility of plain X-rays in the diagnosis of diabetic foot osteomyelitis. *Int J Low Extrem Wounds* 2013;**12**:12–5.
57. Simpson AH, Deakin M, Latham JM. Chronic osteomyelitis. The effect of the extent of surgical resection on infection-free survival. *J Bone Joint Surg Br* 2001;**83**:403–7.
58. Pittet D, Wyssa B, Herter-Clavel C, Kursteiner K, Vaucher J, Lew PD. Outcome of diabetic foot infections treated conservatively: a retrospective cohort study with long-term follow-up. *Arch Intern Med* 1999;**159**:851–6.

59. Jeffcoate WJ, Lipsky BA. Controversies in diagnosing and managing osteomyelitis of the foot in diabetes. *Clin Infect Dis* 2004;39:115–22.
60. Lazaro-Martinez JL, Javier Aragon-Sanchez J, Garcia-Morales E. Antibiotics versus conservative surgery for treating diabetic foot osteomyelitis: a randomized comparative trial. *Diabetes Care* 2014;37:789–95.
61. Lazzarini I, Lipsky BA, Mader JT. Antibiotic treatment of osteomyelitis: what have we learned from 30 years of clinical trials? *Int J Infect Dis* 2005;9:127–38.
62. Tone A, Nguyen S, Devenny F, Topolinski H, Valette M, Cazaubiel M, et al. Six-week versus twelve-week antibiotic therapy for nonsurgically treated diabetic foot osteomyelitis: a multicenter open-label controlled randomized study. *Diabetes Care* 2015;38:302–7.
63. Lipsky BA, Kuss M, Edmonds M, Reyzman A, Sigal F. Topical application of a gentamicin-collagen sponge combined with systemic antibiotic therapy for the treatment of diabetic foot infections of moderate severity. *J Am Podiatr Med Assoc* 2012;102:223–32.
64. Diehr S, Hamp A, Jamieson B, Mendoza M. Clinical inquiries. Do topical antibiotics improve wound healing? *J Fam Pract* 2007;56:140–4.
65. Gottrup F, Apelqvist J, Bjarnsholt T, Cooper R, Moore Z, Peters Ej, et al. EWMA document: Antimicrobials and non-healing wounds. Evidence, controversies and suggestions. *J Wound Care* 2013;22:1–89.
66. White R, McIntosh C. Topical therapies for diabetic foot ulcers: standard treatments. *J Wound Care* 2008;17:426–32.
67. Varga M, Sixta B, Bem R, Matia I, Jirkovska A, Adamec M. Application of gentamicin-collagen sponge shortened wound healing time after minor amputations in diabetic patients—a prospective, randomised trial. *Arch Med Sci* 2014;10:283–7.
68. Lipsky BA, Holroyd KJ, Zasloff M. Topical versus systemic antimicrobial therapy for treating mildly infected diabetic foot ulcers: a randomized, controlled, double-blinded, multicenter trial of pexiganan cream. *Clin Infect Dis* 2008;47:1537–45.
69. Bergin SM, Wright P. Silver based wound dressings and topical agents for treating diabetic foot ulcers. *Cochrane Database Syst Rev* 2006;1:CD005082.
70. Dumville JC, Deshpande S, O'Meara S, Speak K. Foam dressings for healing diabetic foot ulcers. *Cochrane Database Syst Rev* 2013;6:CD009111.
71. Jeffcoate WJ, Price PE, Phillips CJ, et al. Randomised controlled trial of the use of three dressing preparations in the management of chronic ulceration of the foot in diabetes. *Health Technol Assess* 2009;13:1–86.
72. Dumville JC, Deshpande S, O'Meara S, Speak K. Hydrocolloid dressings for healing diabetic foot ulcers. *Cochrane Database Syst Rev* 2012;2:CD009099.
73. Dumville JC, O'Meara S, Deshpande S, Speak K. Alginic acid dressings for healing diabetic foot ulcers. *Cochrane Database Syst Rev* 2012;2:CD009110.
74. Jeffcoate WJ, Harding KG. Diabetic foot ulcers. *Lancet* 2003;361:1545–51.
75. O'Meara S, Al-Kurd D, Ologun Y, Ovington LG, Martyn-St James M, Richardson R. Antibiotics and antiseptics for venous leg ulcers. *Cochrane Database Syst Rev* 2014;1:CD003557.
76. Leese G, Nathwani D, Young M, Seaton A, Kennon B, Hopkinson H, et al. Use of antibiotics in people with diabetic foot disease: a consensus statement. *Diabet Foot J* 2009;12:1–10.
77. Chantelau E, Tanudjaja T, Altenhöfer F, Ersanli Z, Lacigova S, Metzger C. Antibiotic treatment for uncomplicated neuropathic forefoot ulcers in diabetes: a controlled trial. *Diabet Med* 1996;13:156–9.
78. Hirschl M, Hirschl AM. Bacterial flora in mal perforant and antimicrobial treatment with ceftriaxone. *Cancer Chemotherapy* 1992;38:275–80.
79. Oien RF, Forsell HW. Ulcer healing time and antibiotic treatment before and after the introduction of the Registry of Ulcer Treatment: an improvement project in a national quality registry in Sweden. *BMJ Open* 2013;3:e003091.
80. Fisher TK, Scimeca CL, Bharara M, Mills Sr JL, Armstrong DG. A step-wise approach for surgical management of diabetic foot infections. *J Vasc Surg* 2010;52:72–5.
81. Frykberg RG, Wittmayer B, Zgonis T. Surgical management of diabetic foot infections and osteomyelitis. *Clin Podiatr Med Surg* 2007;24:469–82.
82. Lipsky BA, Berendt AR, Deery HG, Embil JM, Joseph WS, Karchmer AW, et al. Diagnosis and treatment of diabetic foot infections. *Plast Reconstr Surg* 2006;117:212–38.
83. Armstrong DG, Frykberg RG. Classifying diabetic foot surgery: toward a rational definition. *Diabet Med* 2003;20:329–31.
84. Caputo GM, Cavanagh PR, Ulbrecht JS, Gibbons GW, Karchmer AW. Assessment and management of foot disease in patients with diabetes. *N Engl J Med* 1994;331:854–60.
85. van Baal JG. Surgical treatment of the infected diabetic foot. *Clin Infect Dis* 2004;39:123–8.
86. Faglia E, Clerici G, Caminiti M, Quarantiello A, Gino M, Morabito A. The role of early surgical debridement and revascularization in patients with diabetes and deep foot space abscess: retrospective review of 106 patients with diabetes. *J Foot Ankle Surg* 2006;45:220–6.
87. Edelson GW, Armstrong DG, Lavery LA, Caicco G. The acutely infected diabetic foot is not adequately evaluated in an inpatient setting. *Arch Intern Med* 1996;156:2373–8.
88. Aragón-Sánchez J. Seminar review: a review of the basis of surgical treatment of diabetic foot infections. *Int J Low Extrem Wounds* 2011;10:33–65.
89. Rauwerda JA. Foot debridement: anatomic knowledge is mandatory. *Diabetes Metab Res Rev* 2000;16:23–6.
90. Eneroth M, Larsson J, Apelqvist J. Deep foot infections in patients with diabetes and foot ulcer: an entity with different characteristics, treatments, and prognosis. *J Diabetes Complications* 1999;13:254–63.
91. Taylor Jr LM, Porter JM. The clinical course of diabetics who require emergent foot surgery because of infection or ischemia. *J Vasc Surg* 1987;6:454–9.
92. Armstrong DG, Lavery LA. Negative pressure wound therapy after partial diabetic foot amputation: a multicentre, randomised controlled trial. *Lancet* 2005;366:1704–10.
93. Edmonds ME. Progress in care of the diabetic foot. *Lancet* 1999;354:270–2.
94. Ledermann HP, Morrison WB, Schweitzer ME. Is soft-tissue inflammation in pedal infection contained by fascial planes? MR analysis of compartmental involvement in 115 feet. *AJR Am J Roentgenol* 2002;178:605–12.
95. Vartanian VM, Karchmer AW, Giurini JM, Rosenthal DI. Is there a role for imaging in the management of patients with diabetic foot? *Skeletal Radiol* 2009;38:633–6.
96. Aragón-Sánchez J, Cabrera-Galvan JJ, Quintana-Marrero Y, Hernandez-Herrero MJ, Lazaro-Martinez JL, Garcia-Morales E, et al. Outcomes of surgical treatment of diabetic foot osteomyelitis: a series of 185 patients with histopathological confirmation of bone involvement. *Diabetologia* 2008;51:1962–70.
97. Aragón-Sánchez J, Quintana-Marrero Y, Lazaro-Martinez JL, Hernandez-Herrero MJ, Garcia-Morales E, Beneit-Montesinos JV, et al. Necrotizing soft-tissue infections in the feet of patients with diabetes: outcome of surgical treatment and factors associated with limb loss and mortality. *Int J Low Extrem Wounds* 2009;8:141–6.
98. Société de Pathologie Infectieuse de Langue Française. Management of diabetic foot infections. Short text. Société de Pathologie Infectieuse de Langue Française. *Med Mal Infect* 2007;37:1–25.
99. Ha Van G, Siney H, Danan JP, Sachon C, Grimaldi A. Treatment of osteomyelitis in the diabetic foot. Contribution of conservative surgery. *Diabetes Care* 1996;19:1257–60.
100. Aragón-Sánchez J, Lazaro-Martinez JL, Hernandez-Herrero C, Campillo-Vilorio N, Quintana-Marrero Y, Garcia-Morales E, et al. Does osteomyelitis in the feet of patients with diabetes really recur after surgical treatment? Natural history of a surgical series. *Diabet Med* 2012;29:813–8.
101. Aragón-Sánchez J. Treatment of diabetic foot osteomyelitis: a surgical critique. *Int J Low Extrem Wounds* 2010;9:37–59.
102. Tan JS, Friedman NM, Hazelton-Miller C, Flanagan JP, File Jr TM. Can aggressive treatment of diabetic foot infections reduce the need for above-ankle amputation? *Clin Infect Dis* 1996;23:286–91.
103. Gibbons GW. The diabetic foot: amputations and drainage of infection. *J Vasc Surg* 1987;5:791–3.
104. Chang BB, Darling 3rd RC, Paty PS, Lloyd WE, Shah DM, Leather RP. Expedited management of ischemic invasive foot infections. *Cardiovasc Surg* 1996;4:792–5.
105. Armstrong DG, Lipsky BA. Diabetic foot infections: stepwise medical and surgical management. *Int Wound J* 2004;1:123–32.
106. Cecilia-Matilla A, Lázaro-Martínez JL, Aragón-Sánchez J, García-Álvarez Y, Chana-Valero P, Beneit-Montesinos JV. Influence of the location of nonischemic diabetic forefoot osteomyelitis on time to healing after undergoing surgery. *Int J Low Extrem Wounds* 2013;12:184–8.
107. Tisi PV, Than MM. Type of incision for below knee amputation. *Cochrane Database Syst Rev* 2014;4:CD003749.
108. Akhtar MS, Khan AH, Khurram MF, Ahmad I. Inferiorly based thigh flap for reconstruction of defects around the knee joint. *Indian J Plast Surg* 2014;47:221–6.
109. Berendt AR, Peters Ej, Bakker K, Embil JM, Eneroth M, Hincliffe RJ, et al. Diabetic foot osteomyelitis: a progress report on diagnosis and a systematic review of treatment. *Diabetes Metab Res Rev* 2008;24:145–61.
110. Yarwood-Ross L, Dignon AM. NPWT and moist wound dressings in the treatment of the diabetic foot. *Br J Nurs* 2012;21:30–2.
111. Blume PA, Walters J, Payne W, Ayala J, Lantis J. Comparison of negative pressure wound therapy using vacuum-assisted closure with advanced moist wound therapy in the treatment of diabetic foot ulcers: a multicenter randomized controlled trial. *Diabetes Care* 2008;31:631–6.
112. Noble-Bell G, Forbes A. A systematic review of the effectiveness of negative pressure wound therapy in the management of diabetes foot ulcers. *Int Wound J* 2008;5:233–42.
113. Guffanti A. Negative pressure wound therapy in the treatment of diabetic foot ulcers: a systematic review of the literature. *J Wound Ostomy Continence Nurs* 2014;41:233–7.
114. Dumville JC, Hincliffe RJ, Cullum N, Game F, Stubbs N, Sweeting M, et al. Negative pressure wound therapy for treating foot wounds in people with diabetes mellitus. *Cochrane Database Syst Rev* 2013;10:CD010318.
115. Dale AP, Saeed K. Novel negative pressure wound therapy with instillation and the management of diabetic foot infections. *Curr Opin Infect Dis* 2015;28:151–7.
116. Kim PJ, Attinger CE, Steinberg JS, Evans KK, Powers KA, Hung RW, et al. The impact of negative-pressure wound therapy with instillation compared with standard negative-pressure wound therapy: a retrospective, historical, cohort, controlled study. *Plast Reconstr Surg* 2014;133:709–16.
117. Malacarne S, Paoli C, Philippe J. Importance of off loading in the treatment of foot diabetic ulcers. *Rev Med Suisse* 2011;7:1267–8.
118. Lewis J, Lipp A. Pressure-relieving interventions for treating diabetic foot ulcers. *Cochrane Database Syst Rev* 2013;1:CD002302.
119. Frykberg RG, Bevilacqua NJ, Habershaw G. Surgical off-loading of the diabetic foot. *J Am Podiatr Med Assoc* 2010;100:369–84.

120. Dorresteijn JA, Kriegsman DM, Assendelft WJ, Valk GD. Patient education for preventing diabetic foot ulceration. *Cochrane Database Syst Rev* 2014;12:CD001488.
121. Gravely SS, Hensley BK, Hagood-Thompson C. Comparison of three types of diabetic foot ulcer education plans to determine patient recall of education. *J Vasc Nurs* 2011;29:113–9.
122. Kranke P, Bennett MH, Martyn-St James M, et al. Hyperbaric oxygen therapy for chronic wounds. *Cochrane Database Syst Rev* 2015;6:CD004123.
123. Londahl M, Katzman P, Nilsson A, Hammarlund C. Hyperbaric oxygen therapy facilitates healing of chronic foot ulcers in patients with diabetes. *Diabetes Care* 2010;33:998–1003.
124. Stoekenbroek RM, Santema TB, Legemate DA, Ubbink DT, van den Brink A, Koelemay MJ. Hyperbaric oxygen for the treatment of diabetic foot ulcers: a systematic review. *Eur J Vasc Endovasc Surg* 2014;47:647–55.
125. Oliveira N, Rosa P, Borges L, Dias E, Oliveira F, Cássio I. Treatment of diabetic foot complications with hyperbaric oxygen therapy: a retrospective experience. *Foot Ankle Surg* 2014;20:140–3.
126. Berendt AR. Counterpoint: hyperbaric oxygen for diabetic foot wounds is not effective. *Clin Infect Dis* 2006;43:193–8.
127. Cruciani M, Lipsky BA, Mengoli C, de Lalla F. Granulocyte-colony stimulating factors as adjunctive therapy for diabetic foot infections. *Cochrane Database Syst Rev* 2013;8:CD006810.
128. Mulder G, Tallis AJ, Marshall VT, Mozingo D, Phillips L, Pierce GF, et al. Treatment of nonhealing diabetic foot ulcers with a platelet-derived growth factor gene-activated matrix (GAM501): results of a phase 1/2 trial. *Wound Repair Regen* 2009;17:772–9.
129. Ma C, Hernandez MA, Kirkpatrick VE, Liang LJ, Nouvong AL, Gordon II. Topical platelet-derived growth factor vs. placebo therapy of diabetic foot ulcers offloaded with windowed casts: a randomized, controlled trial. *Wounds* 2015;27:83–91.
130. Buchberger B, Follmann M, Freyer D, Huppertz H, Ehm A, Wasem J. The evidence for the use of growth factors and active skin substitutes for the treatment of non-infected diabetic foot ulcers (DFU): a health technology assessment (HTA). *Exp Clin Endocrinol Diabetes* 2011;119:472–9.
131. Martinez-Zapata MJ, Martí-Carvajal AJ, Solà I, Expósito JA, Bolíbar I, Rodríguez L, et al. Autologous platelet-rich plasma for treating chronic wounds. *Cochrane Database Syst Rev* 2012;10:CD006899.
132. Hanselman AE, Lalli TA, Santrock RD. Topical review: Use of fetal tissue in foot and ankle surgery. *Foot Ankle Spec* 2015;8:297–304. <http://dx.doi.org/10.1177/1938640015578513>.
133. Belch J, Hiatt WR, Baumgartner I, Driver IV, Nikol S, Norgren L, et al. Effect of fibroblast growth factor NV1FGF on amputation and death: a randomised placebo-controlled trial of gene therapy in critical limb ischaemia. *Lancet* 2011;377:1929–37.
134. Moazzami K, Moazzami B, Roohi A, Nedjat S, Dolmatova E. Local intramuscular transplantation of autologous mononuclear cells for critical lower limb ischaemia. *Cochrane Database Syst Rev* 2011;12:CD008347.
135. Franz RW, Parks A, Shah KJ, Hankins T, Hartman JF, Wright ML. Use of autologous bone marrow mononuclear cell implantation therapy as a limb salvage procedure in patients with severe peripheral arterial disease. *J Vasc Surg* 2009;50:1378–90.
136. Li XY, Zheng ZH, Li XY, Guo J, Zhang Y, Li H, et al. Treatment of foot disease in patients with type 2 diabetes mellitus using human umbilical cord blood mesenchymal stem cells: response and correction of immunological anomalies. *Curr Pharm Des* 2013;19:4893–9.
137. Lee HC, An SG, Lee HW, Park JS, Cha KS, Hong TJ, et al. Safety and effect of adipose tissue-derived stem cell implantation in patients with critical limb ischemia: a pilot study. *Circ J* 2012;76:1750–60.
138. Zuk PA, Zhu M, Mizuno H, Huang J, Futrell JW, Katz AJ, et al. Multilineage cells from human adipose tissue: implications for cell-based therapies. *Tissue Engineering* 2001;7:211–27.
139. Prompers I, Huijberts M, Apelqvist J, Jude E, Piaggesi A, Bakker K, et al. High prevalence of ischaemia, infection and serious comorbidity in patients with diabetic foot disease in Europe. *Diabetologia* 2007;50:18–25.
140. Conte MS. Diabetic revascularization: endovascular versus open bypass—do we have the answer? *Semin Vasc Surg* 2012;25:108–14.
141. Alexandrescu V, Hubermont G. The challenging topic of diabetic foot revascularization: does the angiogenesis-guided angioplasty may improve outcome. *J Cardiovasc Surg (Torino)* 2012;53:3–12.
142. Nather A, Siok Bee C, Keng Lin W, Xin-Bei VC, Liang S, Tambyah PA, et al. Value of team approach combined with clinical pathway for diabetic foot problems: a clinical evaluation. *Diabet Foot Ankle* 2010;1. <http://dx.doi.org/10.3402/dfa.v1i0.5731>.
143. Lowe JR, Raugi GJ, Reiber GE, Whitney JD. Does incorporation of a clinical support template in the electronic medical record improve capture of wound care data in a cohort of veterans with diabetic foot ulcers? *J Wound Ostomy Continence Nurs* 2013;40:157–62.
144. Cornia PB, Amory JK, Fraser S, Saint S, Lipsky BA. Computer-based order entry decreases duration of indwelling urinary catheterization in hospitalized patients. *Am J Med* 2003;114:404–7.
145. Kashef N, Esmaeeli Djavid G, Siroosy M, Taghi Khani A, Hesami Zokai F, Fateh M. Photodynamic inactivation of drug-resistant bacteria isolated from diabetic foot ulcers. *Iran J Microbiol* 2011;3:36–41.
146. Beckmann KH, Meyer-Hamme G, Schröder S. Low level laser therapy for the treatment of diabetic foot ulcers: a critical survey. *Evid Based Complement Alternat Med* 2014;2014:626127.
147. Chhibber S, Kaur T, Sandeep K. Co-therapy using lytic bacteriophage and linezolid: effective treatment in eliminating methicillin resistant *Staphylococcus aureus* (MRSA) from diabetic foot infections. *PLoS One* 2013;8:56022.
148. Bus SA, Hazenberg CE, Klein M, van Baal JG. Assessment of foot disease in the home environment of diabetic patients using a new photographic foot imaging device. *J Med Eng Technol* 2010;34:43–50.
149. Armstrong DG, Holtz-Neiderer K, Wendel C, Mohler MJ, Kimbriel HR, Lavery LA. Skin temperature monitoring reduces the risk for diabetic foot ulceration in high-risk patients. *Am J Med* 2007;120:1042–6.
150. van Netten JJ, van Baal JG, Liu C, van der Heijden F, Bus SA. Infrared thermal imaging for automated detection of diabetic foot complications. *J Diabetes Sci Technol* 2013;7:1122–9.
151. Oe M, Yotsu RR, Sanada H, Nagase T, Tamaki T. Thermographic findings in a case of type 2 diabetes with foot ulcer and osteomyelitis. *J Wound Care* 2012;21:274–8.
152. Hazenberg CE, van Netten JJ, van Baal SG, Bus SA. Assessment of signs of foot infection in diabetes patients using photographic foot imaging and infrared thermography. *Diabetes Technol Ther* 2014;16:370–7.
153. Yousefi F, Nabipour I, Kalantarhormoz M, Assadi T, Raeisi A, Assadi M. Quantum dot-based diabetic foot mapping for diagnosing osteomyelitis and Charcot neuroarthropathy. *Med Hypotheses* 2015;85:7–9.
154. Pataky Z, Faravel L, Da Silva J, Assal J. A new ambulatory foot pressure device for patients with sensory impairment. A system for continuous measurement of plantar pressure and a feed-back alarm. *J Biomechanics* 2000;33:1135–8.
155. Turan Y, Ertuğrul BM, Lipsky BA, Bayraktar K. Does physical therapy and rehabilitation improve outcomes for diabetic foot ulcers? *World J Exp Med* 2015;5:130–9.